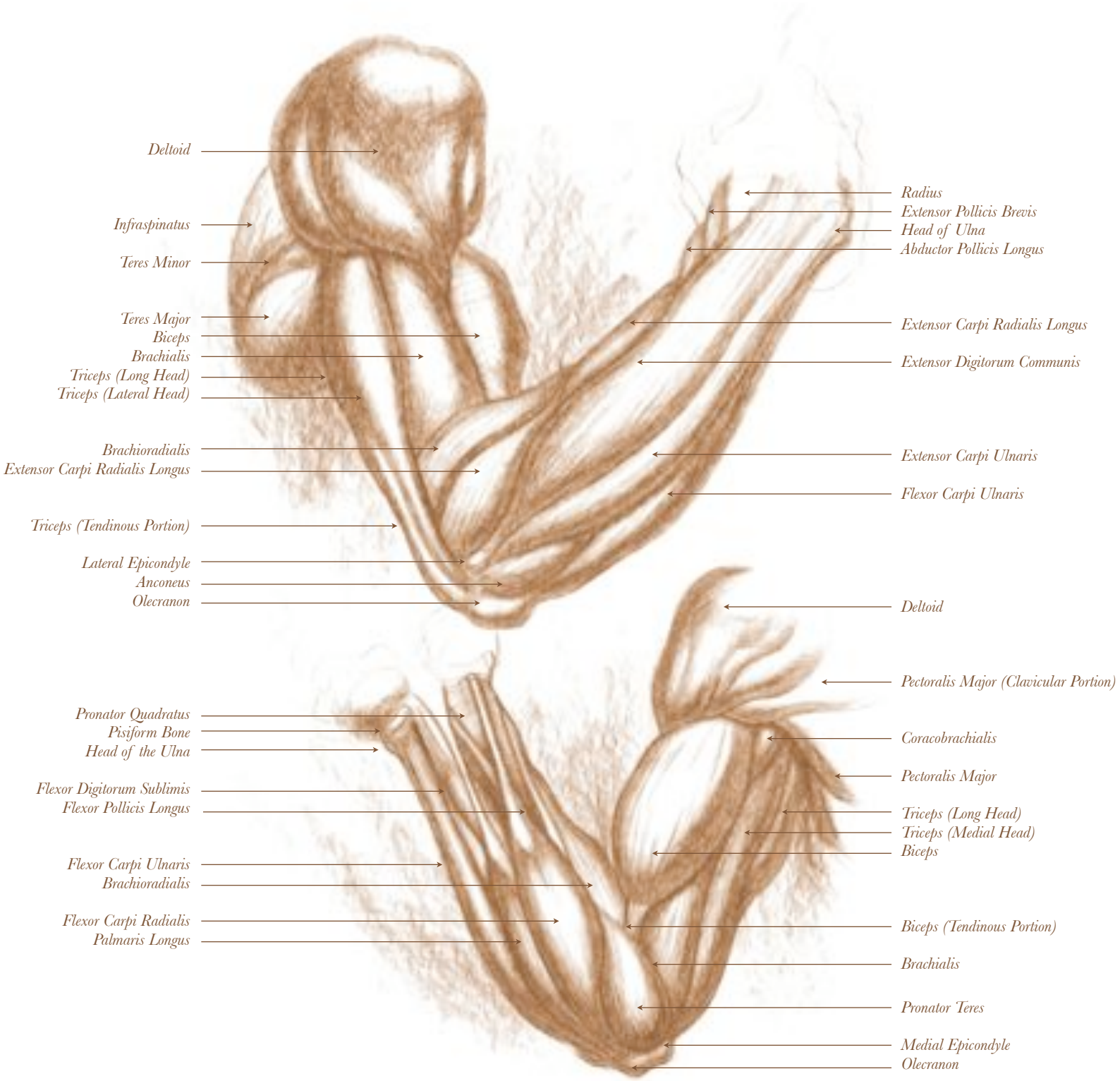

"Écorché, Muscles of the Human Arm, Lateral & Medial View III"

Humanis Anatomicae

© Copyright 2008 by Michael M. Hensley